



PATIENT PRESENTING CLINICAL SIGNS

Tori Lee History: Diarrhea past month but getting worse.

SPECIES Physical Examination: N/A.

Feline Urinalysis: N/A.

CBC: N/A.

BREED Serum Biochemistry: N/A.

DSH Radiographic Findings: N/A.

SEX

FS

AGE

6 months

ULTRASONOGRAPHIC EXAMINATION OF THE ABDOMEN

Urinary System

Full urinary bladder with normal thickness and appearance of the wall. Normal anechoic urine with no sediment or uroliths evident.

WEIGHT Normal trigone area, proximal urethra, and iliac blood vessels.

5.9 # Normal iliac lymph nodes. Ureters not visualized.

INTERPRETED BY

Remo Lobetti, BVSc,
MMedVet (Med), PhD, Dipl.
ECVIM

Normal renal size (left 3.9 cm, right 3.6 cm), echogenic appearance, cortico-medullary differentiation, pelvis, and capsule.

Reproductive System

N/A.

IMAGING PERFORMED BY

Dr Paul Kim

Adrenal Glands

Normal shape, echogenic appearance, position, and size. Left 1.12 x 0.29 cm, right 0.8 x 0.23 cm.

HOSPITAL NAME

Ridgefield Park Animal
Hospital

Spleen

Normal size and echogenic appearance. Smooth homogenous parenchyma, regular capsule, and normal vasculature. No evidence of inflammatory, neoplastic, infarction, or infiltrative changes noted.

REFERRING VET

Dr Paul Kim

Liver

Normal size, echogenic appearance, and portal markings. No nodules or masses evident. Full gall bladder containing normal anechoic bile. Normal thickness and appearance of the gall bladder wall. Normal bile duct.

INVOICE

303137

Gastrointestinal

DATE

7/21/22

Normal appearance of the stomach, duodenum, small intestine, ileo-cecal junction, and colon with no loss of layering, normal wall thickness and peristaltic activity, and no distension of the lumen. Fluid within the stomach.



PATIENT *Pancreas*

Tori Lee Normal size (0.3 cm) and echogenic appearance. Regular capsule. Normal echogenic appearance of the mesentery and fat surrounding the pancreas.

SPECIES *Free Abdomen*

Feline Mesenteric lymphadenomegaly (1.9 cm) with normal shape and echogenic appearance. No ascites.

BREED

DSH

ULTRASONOGRAPHIC FINDINGS

Primary Findings:

SEX

FS

- Fluid-filled stomach.
- Mesenteric lymphadenomegaly.

AGE

6 months

Secondary Findings:

- None.

WEIGHT

5.9 #

INTERPRETATION OF THE FINDINGS & FURTHER RECOMMENDATIONS

The fluid-filled stomach is most likely an incidental finding, however, with the presenting clinical signs gastroenteropathy needs to be considered with possible etiologies being inflammatory bowel disease, dietary hypersensitivity, and parasitic enteritis (helminths, protozoa).

The most likely etiology for the lymph nodes would be reactive with lymphadenitis a differential diagnosis.

Further assessment would be fecal analysis, cobalamin assay, and possibly FNA cytology of the lymph nodes and endoscopy of the upper GI tract with biopsies.

Specific therapy would be dependent on an etiological diagnosis. Symptomatic therapy would be novel protein/hypoallergenic diet, cobalamin supplementation, course of fenbendazole and/or metronidazole, and possible prednisolone.

INTERPRETED BY

Remo Lobetti, BVSc,
MMedVet (Med), PhD, Dipl.
ECVIM

IMAGING PERFORMED BY

Dr Paul Kim

HOSPITAL NAME

Ridgefield Park Animal
Hospital

REFERRING VET

Dr Paul Kim

INVOICE

303137

DATE

7/21/22



PATIENT **IMAGES**
Tori Lee **Stomach**

SPECIES

Feline

BREED

DSH

SEX

FS

AGE

6 months

WEIGHT

5.9 #

INTERPRETED BY

Remo Lobetti, BVSc,
MMedVet (Med), PhD, Dipl.
ECVIM

IMAGING PERFORMED BY

Dr Paul Kim

HOSPITAL NAME

Ridgefield Park Animal
Hospital

REFERRING VET

Dr Paul Kim



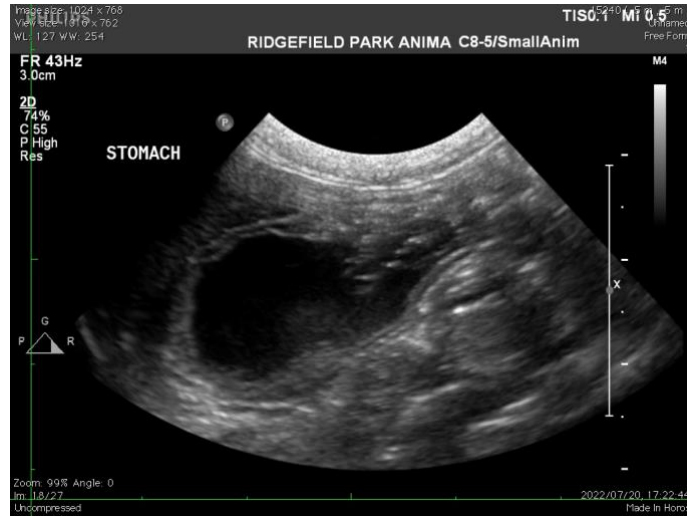

Mesenteric lymph node



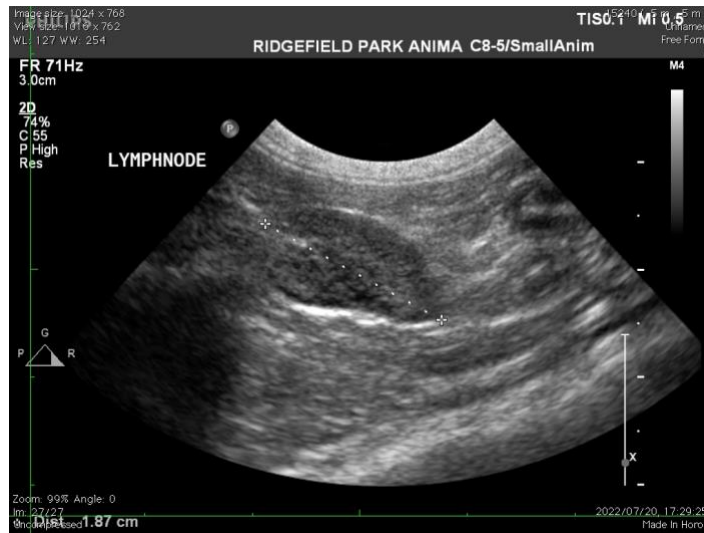

INVOICE

303137

DATE

7/21/22

The information and recommendations provided are based on the images presented by the referring veterinarian. No evaluation can be communicated regarding pathology that was not visible in the image/video clips provided.

Thank you for this referral. If the clinical or image interpretation does not parallel your findings or if I can be of any further assistance, please contact me.

Remo Lobetti, BVSc, MMedVet (Med), PhD, Dipl. ECVIM (Internal Medicine)
rlobetti@mweb.co.za